Eyelid Cutaneous Horn

Sir,

We read with great interest the article by Oludiran *et al.*, "Cutaneous horns in an African population", reporting their experiences with six patients who had cutaneous horns on scalp and extremities.^[1] In this article we want to present a patient with an eyelid cutaneous horn.

Cutaneous horn is a relatively rare tumor, most often arising on sun-exposed skin in elderly men.[2] The important issue is not the horn itself, which is dead keratin, but rather the underlying condition, which may be benign, premalignant, or malignant.[3] Our patient, a 78-year-old farmer, presented with a 3-year history of a slowly growing lesion on his left lower eyelid. Physical examination revealed a solitary firm horn like projection, 5 cm in height with a hyperkeratotic surface without associated lymphadenopathy [Figure 1]. The lesion was completely excised surgically. Histology was reported as well-differentiated squamous cell carcinoma [Figure 2]. Investigations showed no metastases. The patient underwent two additional operations to achieve free surgical margins. On follow up, patient had an uneventful course with no clinical relapse [Figure 3].

Various types of associated lesions may be found at the base of a cutaneous horn, including viral warts, actinic keratosis, keratoacanthoma, seborrheic keratosis, pyogenic granuloma, discoid lupus erythermatosus, verruca vulgaris, Bowen's disease, basal cell carcinoma, and squamous cell carcinoma. [4-7] In a study performed on 48 cases with eyelid horns, by Mencía-Gutiérrez et al., 23% of them were premalignant and malignant.[8] Although it is very difficult to distinguish between benign, premalignant, and malignant lesions, larger size of lesions and tenderness at base of lesions are signs in favor of malignancy. Treatment depends on the type of lesion and its malignant potential.[3] Therefore, prompt diagnosis of the underlying lesion by appropriate biopsy is mandatory. In cases of benign lesions, the biopsy may be both diagnostic and therapeutic, while for malignant tumors, complete surgical excision with appropriate margin is usually required. [3] So, in every patient with cutaneous horn, an underlying disease must be looked for.

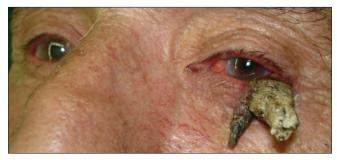

Figure 1: Left lower eyelid cutaneous horn

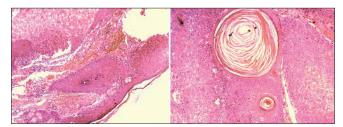

Figure 2: Hematoxylin and eosin-stained sections showing well-differentiated squamous cell carcinoma

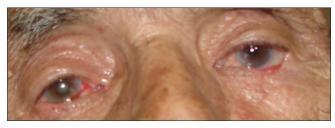

Figure 3: Post-op appearance, after one year

Ezatollah Sadeghi, Hamed Ghoddusi Johari¹, Hamed N Deylami

Department of General Surgery, Kermanshah University of Medical Sciences, ¹Trauma Research Center, Shiraz University of Medical Sciences, Iran E-mail: ghoddusih@yahoo.com

REFERENCES

- Oludiran OO, Ekanem VJ. Cutaneous horns in an African population. J Cutan Aesthet Surg 2011;4:197-200.
- Bondeson J. Everard home, John hunter, and cutaneous horns: A historical review. Am J Dermatopathol 2001;23:362-9.
- Nthumba PM. Giant cutaneous horn in an African woman: A case report. J Med Case Reports 2007;1:170.
- Vano-Galvan S, Sanchez-Olaso A. Images in clinical medicine. Squamous cell carcinoma manifesting as a cutaneous horn. N Engl J Med 2008;359:e10.
- 5. Findlay RF, Lapins NA. Pyogenic granuloma simulating a cutaneous

- horn. Cutis 1983;31:610-2.
- Dabski K, Stoll HL Jr. Cutaneous horn arising in chronic discoid lupus erythematosus. Arch Dermatol 1985;121:837-8.
- 7. Gould JW, Brodell RT. Giant cutaneous horn associated with verruca vulgaris. Cutis 1999;64:111-2.
- 8. Mencía-Gutiérrez E, Gutiérrez-Díaz E, Redondo-Marcos I, Ricoy JR, García-Torre JP. Cutaneous horns of the eyelid: A clinicopathological study of 48 cases. J Cutan Pathol 2004;31:539-43.

Access this article online	
Quick Response Code:	Website: www.jcasonline.com
	DOI: 10.4103/0974-2077.99464