# **Side-Effects from Follicular Unit Extraction in Hair Transplantation**

Dear Editor,

Since the mid 1990s, elliptical donor harvesting has been the preferred method for obtaining follicular groupings for hair transplantation.[1] Over the past decade, follicular unit extraction (FUE) has become an increasingly popular method for obtaining donor hair. [2,3] FUE uses manual, motorized or robotic devices to remove individual follicular groupings from the donor region. [4-6] The primary advantage of FUE over elliptical donor harvesting is the lack of a linear scar where the donor hair is harvested and then sutured or stapled closed [Figures 1 and 2]. This can be a major advantage in patients who wear their hair short, as in a military cut. While FUE has the advantage of no linear scar, it presents other challenges and potential long-term side-effects.

Some patients and physicians have the misconception that there are no scars associated with FUE. This is however not the case. As with a full-thickness cutaneous incision, a scar is created with the 1 mm punch utilized

to harvest each follicular grouping. The majority of scars are not visible to the human eye, but some scars are visible as pinpoint white atrophic macules [Figure 3]. They are of no practical concern and are aesthetically far less noticeable than a linear scar for most patients, but patients should be made aware that these pinpoint white scars may be visible on close inspection with short hair.

In an attempt to harvest the maximum amount of donor hair, some physicians harvest follicular units from areas of the scalp that are vulnerable to future hair loss, such as the upper and lower posterior occiput [Figure 4]. If physicians harvest follicular groupings from these high-risk areas and transplant these follicles together in a given location, there is a chance that these recipient areas will thin out or bald completely in the future. To minimize the cosmetic impact of this, all harvested grafts, from both high- and low-risk regions, should be mixed together. This way, there will not be an unnatural distribution of transplanted hair as the hair is lost.

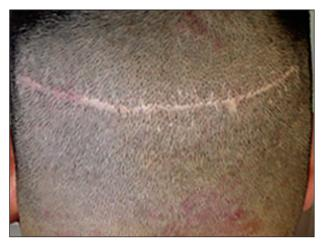

Figure 1: A single linear scar from donor strip harvesting

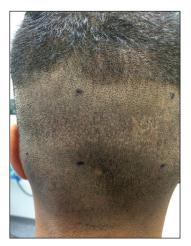

Figure 3: White atrophic macules can be seen in the donor area following follicular unit extraction

### Table 1: Potential side-effects of FUE

Temporary or long-term numbness in posterior scalp

Pinpoint white scars in donor region
Harvesting of grafts from donor area with increased risk of future loss
"Moth-eaten" "pseudosyphilitic" appearance in donor region
Necrosis or cyst formation in donor region
Infection

Furthermore, irrespective of whether FUE is performed by manual, motorized or robotic punches, there is the risk of a clinically apparent depletion of hair from the donor region as with donor elliptical harvesting. This may create an iatrogenic "motheaten" or "pseudo-syphilitic" appearance. In addition, proper spacing and removal of harvested follicular groupings is vital to reduce the risk of necrosis and cyst formation. [7,8] No one knows how many follicular groupings can be safely harvested from the donor region with FUE. The incisions with FUE are more widespread than those with

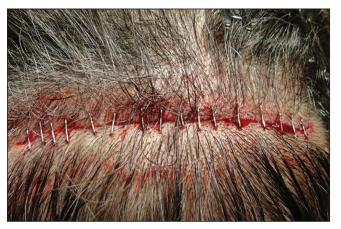

Figure 2: Staples or sutures are used to close the donor area following the strip method

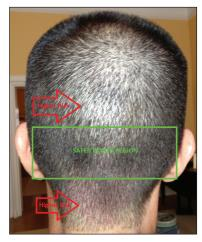

Figure 4: Safe donor area remains just above and below the nuchal ridge in the occipital scalp

an ellipse. It is unknown how this will affect the clinical appearance of a patient's hair in the donor region over time as hair loss progresses. As a result, physicians should be cautious about the total number of follicular groupings harvested from the donor region. By trying to create maximum density in the frontal scalp, physicians can paradoxically create thinning, see-through hair in donor area.

FUE is an effective and useful modality for obtaining donor hair. It creates less-visible scarring than elliptical donor harvesting. As with any surgical technique, there are limitations and side-effects from the procedure, but it is the preferred method for patients who wear their hair short or simply do not want a linear scar on their scalp. Patients and physicians who are aware of the short- and long-term risks of FUE are less likely to be disappointed when they occur. See Table 1 for a summary of the potential side-effects of FUE.

## Marc R. Avram, Nicole Rogers<sup>1</sup>, Shannon Watkins

Department of Dermatology, Weill Cornell Medical Center, New York Presbyterian Hospital, New York, ¹Old Metairie Dermatology, Hair Restoration of the South, LA, USA E-mail: mavram@dravram.com

### REFERENCES

- Limmer BL. Elliptical donor stereoscopically assisted micrografting as an approach to further refinement in hair transplantation. J Dermatol Surg Oncol 1994;20:789-93.
- Harris JA. Follicular unit extraction. Facial Plast Surg Clin North Am 2013;21:375-84.
- Rassman WR, Bernstein RM, McClellan R, Jones R, Worton E, Uyttendaele H. Follicular unit extraction: minimally invasive surgery for hair transplantation. Dermatol Surg 2002;28:720-8.
- Cole JP. An analysis of follicular punches, mechanics, and dynamics in follicular unit extraction. Facial Plast Surg Clin North Am 2013;21:437-47.

- Harris JA. New methodology and instrumentation for follicular unit extraction: Lower follicle transection rates and expanded patient candidacy. Dermatol Surg 2006;32:56-61; discussion 61-2.
- 6. Rose PT, Nusbaum B. Robotic hair restoration. Dermatol Clin 2014;32:97-107.
- Karaçal N, Uraloğlu M, Dindar T, Livaoğlu M. Necrosis of the donor site after hair restoration with follicular unit extraction (FUE): A case report. J Plast Reconstr Aesthet Surg 2012;65:e87-9.
- 8. Poswal A, Bhutia S, Mehta R. When FUE goes wrong! Indian J Dermatol 2011;56:517-9.

# Access this article online Quick Response Code: Website: www.jcasonline.com DOI: 10.4103/0974-2077.146681