https://jcasonline.com/



**Original** Article

Journal of Cutaneous and Aesthetic Surgery



Article in Press

# Comparison of efficacy and safety of low-fluence neodymium-doped yttrium aluminium garnet laser versus glycolic acid peeling in patients of melasma: A split-face study

Raina Arora<sup>1</sup>, Shreya Malhan<sup>1</sup>, Ravneet Kaur<sup>1</sup>, Dimple Chopra<sup>1</sup>, Maninder Kaur<sup>2</sup>, Sharang Gupta<sup>1</sup> Departments of <sup>1</sup>Dermatology, <sup>2</sup>Biochemistry, Government Medical College, Patiala, Punjab, India.

\*Corresponding author: Sharang Gupta, Department of Dermatology, Government Medical College, Patiala, Punjab, India.

drsharanggupta97@gmail.com

Received: 09 May 2024 Accepted: 22 January 2025 Epub Ahead of Print: 06 March 2025 Published:

DOI 10.25259/jcas\_43\_24

Quick Response Code:



## ABSTRACT

**Objectives:** To compare the efficacy and safety of low-fluence neodymium-doped yttrium aluminium (Nd:YAG) laser and glycolic acid peeling in Melasma

**Material and Methods:** 80 patients of clinically diagnosed melasma were treated with 3 sessions of low-fluence Nd: YAG laser on the right side of the face. For the left side, initial 2 sessions of GA 35% and later 3 sessions of GA 70% were done. Outcome was measured as percentage reduction in melasma area and severity index (MASI) score.

**Results:** Statistically significant reduction in mean MASI score was recorded with both the modalities, though the total reduction with Nd: YAG laser was found to be significantly more compared to the reduction with GA peeling (P = 0.003). Erythema was the most common side effect observed with both treatments. Delayed side effects were not seen with GA peeling but one patient developed hyperpigmentation after Nd: YAG laser treatment.

**Conclusion:** Laser sessions have the added advantage over GA peeling requiring comparatively fewer sessions while being equally or more efficacious. Immediate side effects are more common with GA peeling, while delayed side effects are more common with laser therapy.

Keywords: Glycolic acid, Melasma, Q-switched Nd: YAG laser

# INTRODUCTION

Melasma is an acquired hyperpigmentary disorder characterized by light to dark brown poorly circumscribed symmetrically distributed macules predominantly on sun-exposed parts of the face.<sup>1</sup> Factors such as sun exposure, pregnancy, hormonal imbalance, genetic susceptibility, thyroid disorders, stress, and certain drugs could act as a triggering factor for this disease.<sup>2,3</sup> The treatment of melasma is challenging due to its multifactorial pathogenesis leading to chronic and relapsing lesions and thus a multimodal approach is required for effective management.<sup>4</sup> Conventionally, hydroquinone and non-hydroquinone-based depigmenting agents such as arbutin and tretinoin have been used for medical management, though now with increased awareness and affordability chemical peeling and lasers are increasingly becoming popular.<sup>5,6</sup> Chemical peeling acts by accelerating the turnover of epidermal keratinocytes and thus helps in the removal of melanin. Peels can be broadly classified as superficial, medium, and deep according to the depth of action.<sup>7</sup>

This is an open-access article distributed under the terms of the Creative Commons Attribution-Non Commercial-Share Alike 4.0 License, which allows others to remix, transform, and build upon the work non-commercially, as long as the author is credited and the new creations are licensed under the identical terms. ©2025 Published by Scientific Scholar on behalf of Journal of Cutaneous and Aesthetic Surgery

The risk of complications from chemical peels increases proportionately with the concentration of peeling agent used.<sup>5</sup>

Lasers are sources of high-intensity monochromatic coherent light.<sup>8</sup> The low-fluence Q-switched neodymium-doped yttrium aluminium garnet (Nd: YAG) laser is commonly used to treat cutaneous pigmentary lesions. A wavelength of 1064 nm is used for dermal lesions and a shorter wavelength of 532 nm for epidermal melanin.<sup>8,9</sup>

# MATERIAL AND METHODS

This hospital-based, non-randomized split-face interventional study was undertaken on 80 clinically diagnosed patients of facial melasma presenting to the outpatient department of dermatology of a tertiary care center in north India from January 2021 to June 2022.

## Inclusion criteria

- Patients aged more than 18 years
- Patients who gave written informed consent to participate in the study.

## **Exclusion criteria**

- History of pre-existing photodermatosis or patients on photosensitizing drugs
- History of contact dermatitis to glycolic acid (GA) products
- History of keloid formation
- Pregnant and lactating patients
- Patients on isotretinoin and/or tranexamic acid therapy in the past 3 months.
- Patients using topical depigmenting agents in the past 3 months.

Complete history including age, sex, possible risk factors, and clinical examination for the type of melasma was documented and the melasma area and severity index (MASI) were calculated. Wood's lamp examination was performed in every case to know the depth of pigment deposition.

# Procedure

The face was primed with GA 6% cream for minimum of 2 weeks.

# Left side of face

After cleansing the face was degreased with spirit followed by normal saline gauze. Postauricular sensitivity test was performed in every case before the peeling session. GA 35% (BRM chemicals) was applied for 2 and 3 min for the first and second sessions, respectively, which were spaced 2 weeks apart. The subsequent three sessions were spaced 4 weeks apart and the concentration was increased to 70% GA for 2, 3, and 3 min, respectively. Peel was neutralized with sodium bicarbonate solution in water after the desired contact time or till erythema appeared, whichever was earlier. Thus, a total of 5 sessions were performed.

# Right side of face

After degreasing the face with spirit followed by normal saline gauze, topical anesthesia with a eutectic mixture of lignocaine and prilocaine was applied under occlusion for 1 h. Low-fluence Q-switched Nd: YAG laser (Derma India, Chennai) 1064 nm, 4 mm spot size, fluence of 0.3 J/cm<sup>2</sup> was used. A total of three sessions were performed spaced 4 weeks apart and fluence was increased by 0.2 J/cm<sup>2</sup> in every subsequent session. The last three glycolic acid (GA) peel sessions on the left side of the face were performed with concomitant laser sessions on the right side of the face.

## Post-procedure care

An ice pack was applied for 1 min immediately after the procedure. This was followed by emollient which was topped by a broad-spectrum sunscreen (sun protection factor [SPF] > 30).

MASI score and any adverse event, whether immediate (occurring on the same day of therapy) or delayed (occurring after 24 h of procedure) following treatment, were separately noted for each side of the face in every session. Patients were followed up for a minimum of 1 month after completion of the whole therapy. Clinical improvement was assessed as a percentage reduction in MASI score. Statistical analysis was performed using the Statistical Package for the Social Sciences V22.0. The chi-square test was used to compare categorical variables and *t*-test was used to compare quantitative variables. P < 0.05 was considered statistically significant.

# RESULTS

A total of 80 patients (71 females and 9 males) were enrolled in the study but three patients lost to follow-up. The mean age of presentation was  $35.37 \pm 8.66$  years with the mean duration of disease being  $5.09 \pm 5.2$  years. The majority of the patients had a centrofacial pattern, i.e., 48 cases (60%), followed by 29 cases (36.3%) of malar melasma and 3 cases (3.8%) of mandibular melasma. Wood's lamp examination revealed the mixed type of melasma as most prevalent in 45 patients (56.3%) [Table 1]. The baseline mean MASI score on either side of patient's face was  $6.66 \pm 2.42$ . It reduced to  $3.87 \pm 2.07$  (P = 0.002) after three sessions of Nd: YAG laser therapy [Figure 1]. The change in mean MASI score between successive sessions was insignificant, but when compared with baseline, the reduction in MASI score was statistically significant after every session (P < 0.05) [Table 2]. On the left side of the face, the mean MASI score reduced from  $6.66 \pm 2.42$  on the baseline to  $4.40 \pm 2.21$  (P = 0.003) after the fifth session of GA peeling [Figure 1]. As seen with Nd: YAG laser, the change in MASI score between two sessions of GA peeling was not statistically significant (P > 0.05), but the reduction became significant when compared to baseline after the second session of GA peel (P < 0.05) [Table 3].

On comparing the two sides of face, the total reduction in mean MASI score with Nd: YAG laser was found to be significantly more compared to the reduction with GA peeling (P = 0.003) [Table 4 and Figure 2].

Both treatment modalities showed better results in patients of epidermal melasma compared to mixed and dermal melasma. The mean MASI score in epidermal melasma reduced from

Table 1: Demographic profile of patients.				
Mean age of presentation	35.37±8.66 years			
Mean duration of melasma	5.09±5.2 years			
Pattern of melasma	<i>n</i> (%)			
Centro facial	48 (60)			
Malar	29 (36.3)			
Mandibular	3 (3.8)			
Type of melasma				
Epidermal	28 (35)			
Dermal	7 (8.8)			
Mixed	45 (56.3)			

5.97 to 3.07 (P = 0.001) with laser and to 3.67 (P = 0.001) with GA peel. Mixed melasma improved from MASI 6.78 to 4.14 (P = 0.003) with laser and to 4.56 (P = 0.004) with GA peel. For dermal melasma, MASI score reduced from 8.22 to 5.48 (P = 0.011) with laser and to 6.43 (P = 0.013) with GA peel [Tables 5 and 6].

Immediate side effects (seen within 24 h of the procedure) were seen in 11.2% of patients on the side treated with Nd: YAG laser and 21.25% of patients on the side treated with

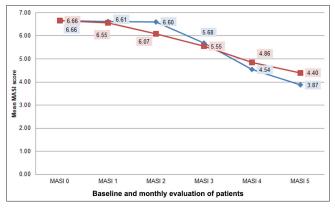

**Figure 1:** Line diagram depicting percentage decrease in melasma area and severity index with Nd:YAG laser versus glycolic acid (GA) peel. Red line: MASI reduction with glycolic acid peeling, Blue line: MASI reduction with low-fluence ND;YAG laser, MASI: Melasma area and severity index, Nd:YAG: neodymium-doped yttrium aluminium garnet.

	n	Mean MASI±SD	On successive	e session	Comparison with baseline	
			Decrease (%)	P-value	Decrease (%)	P-value
MASI 0	80	6.66±2.42	_	_	_	_
MASI 1	77	$5.68 \pm 2.17$	13.9	0.313	14.76	0.061
MASI 2	77	4.54±1.90	20	0.049	31.87	0.001
MASI 3	77	3.87±2.07	14.7	0.7	41.93	< 0.001

MASI: Melasma area and severity index, SD: Standard deviation, Nd:YAG: neodymium-doped yttrium aluminium garne

	n	Mean MASI±SD	On successive session Decrease (%) P-value		Comparison with baseline	
					Decrease (%)	P-value
MASI 0	80	6.66±2.42	_	_	_	_
MASI 1	77	6.55±2.39	1.6	1.00	1.63	1.00
MASI 2	77	6.07±2.32	7.3	0.7	8.78	0.8
MASI 3	77	5.55±2.09	8.5	1.00	16.61	0.032
MASI 4	77	4.86±2.00	12.4	0.820	37.15	0.001
MASI 5	77	4.40±2.21	9.4	0.79	33.97	0.001

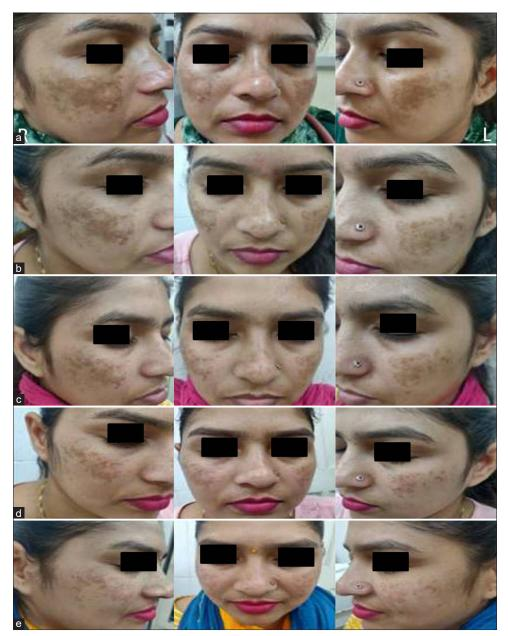

**Figure 2:** (a) Pre-procedure image. (b–e) Results after glycolic acid (GA) peeling on the left side and low-fluence Nd:YAG laser on the right side. Nd:YAG: neodymium-doped yttrium aluminium garnet

GA peel [Table 7]. The most common side effect observed with both treatments was erythema in 7 patients (8.7%) with laser and 8 patients (10%) with GA peeling [Figure 3]. This was followed by stinging sensation in 2 patients (2.5%) with laser and 6 patients (7.5%) with GA peeling. In patients treated with GA peel, one patient developed localized swelling on the face, while two patients developed postinflammatory hyperpigmentation [Figure 4]. Delayed side effects were not seen with GA peeling therapy, but one patient developed hyperpigmentation after 1 month of  $2^{nd}$  session of laser treatment.

#### DISCUSSION

GA is a hydrophilic agent that belongs to the group of  $\alpha$ -hydroxy acids.<sup>10</sup> By its metabolic action, it decreases keratinocyte cohesion at low concentrations whereas at higher concentrations, it stimulates epidermolysis, followed by desquamation and the dispersion of epidermal melanin.<sup>11</sup> Nd: YAG lasers on the other hand, function on the principle of selective photothermolysis. This states that when a specific wavelength of energy is delivered in a time period shorter than the thermal relaxation time of the target chromophore, the energy is confined to the target and thus causes minimal

Table 4: Statistical assessment of mean MASI score for right and left half at baseline and end of treatment.						
Side of face         Pre-treatment MASI         Post-treatment MASI         Percentage of improvement         P-value         P-value						
Right half (Nd:YAG laser)	6.66±2.42	3.87±2.07	41.93	0.002	0.003	
Left half (GA peel)	6.66±2.42	$4.40 \pm 2.21$	33.97	0.003		
MASI Malasma and savarity index. GA: Clycolic acid. Nd:VAC: needymium doned yttrium aluminium garnet						

MASI: Melasma area and severity index, GA: Glycolic acid, Nd:YAG: neodymium-doped yttrium aluminium garnet.

 Table 5: Response of Nd:YAG laser with varying depth of melasma.

	n	MASI 0	MASI 5	Decrease (%)	P-value
Epidermal	27.00	5.97	3.07	48.57	0.001
Dermal	6.00	8.22	5.48	33.33	0.011
Mixed	44.00	6.78	4.14	38.93	0.003

MASI: Melasma area and severity index, GA: Glycolic acid,

Nd:YAG: neodymium-doped yttrium aluminium garnet.

**Table 6:** Response of glycolic acid peeling with varying depth of melisma.

	n	MASI 0	MASI 5	Decrease (%)	P-value	
Epidermal	27.00	5.97	3.67	38.48	0.001	
Dermal	6.00	8.22	6.43	21.73	0.013	
Mixed 44.00 6.78 4.56 32.67 0.004						
MASI: Melasma area and severity index						

damage to the surrounding tissues.<sup>8,12</sup> It has been seen that lasers target mature melanosomes and spare early-stage melanosomes.<sup>13,14</sup> Thereby, both chemical peeling and laser provide targeted cutaneous pigment ablation for rapid and predictable results to a desired cutaneous depth.<sup>6</sup>

In our study, treatment with low-fluence Nd: YAG laser led to a 41.9% reduction in mean MASI score after 3 sessions (P = 0.002). Similar findings were observed by Kaur *et al.*, who reported a 46.11% reduction after 4 sessions of lowfluence Nd: YAG laser.<sup>15</sup> Another study by Kar *et al.* also used low-fluence Nd: YAG laser, but they used a more frequent and greater number of sessions (12 sessions, once/week) and reported a comparable reduction of 47.9% in MASI score.<sup>16</sup> Thus, we can say that it is better to space subsequent sessions wide apart as they can achieve similar results while requiring fewer sessions along with the added benefit of being economically beneficial to the patient, minimizing the hospital visits, and having fewer side effects.

On the side treated with GA peel, MASI score was significantly reduced by 33.3% (P = 0.003). Improvements ranging from 20% to 80% have been reported with varying concentrations of GA peel.<sup>16-19</sup> This wide variation could be because several factors influence the outcome of chemical peeling, such as composition, concentration, or formulation of peeling agent (gel or aqueous-based) and frequency of treatment sessions.<sup>20</sup>

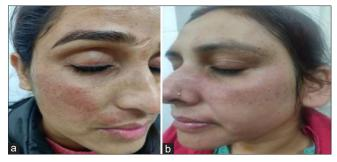

**Figure 3:** (a) Erythema after Nd:YAG laser therapy. (b) Erythema after glycolic acid (GA) peeling. Nd:YAG: neodymium-doped yttrium aluminium garnet.

Studies are still not conclusive about the superiority or efficacy of chemical peel and laser over one another. Similar to our study, Kar *et al.* observed a clinically more significant reduction in MASI score with Nd: YAG laser compared to that with GA peeling, whereas Divya and Kaur and Kar reported comparable MASI scores with low-fluence Nd: YAG laser and GA peeling.<sup>15,16,21</sup> Lack of standardized parameters for laser pigment ablation, variability in skin tones in the Indian population, and differing composition of chemical peeling agents are some of the factors that hinder a comparison between the two modalities. A split-face study aims to minimize patient-related confounding factors.

The study highlights an important but often missed advantage that is of serial photography of the patient. As observed, the mean MASI score reduction between successive sessions of either of the modalities was insignificant but the reduction was significant when compared to the baseline MASI score. Thus, while the patient may not notice the gradual improvement in pigmentation that occurs after each session, a baseline photographic documentation can help make this more evident and thus help in improving patient compliance and satisfaction.

In our study, immediate side effects observed on the same day of the procedure were seen more commonly with GA peel compared to low-fluence Nd: YAG laser. The most common side effect observed with both treatments was selfresolving erythema followed by a stinging sensation. We noticed a proportional increase in side effects with increasing concentration of peeling agent.<sup>5</sup> One of the patients had postinflammatory hyperpigmentation or burns with 70% GA peel. Thus, concentrations of GA reaching deeper dermis should therefore be used with caution in Fitzpatrick skin type IV and V. Priming the skin before the procedure and

Table 7: Immediate side effects observed after procedure.						
	With lase	r	With chemical peel			
	Number of patients	Percentage	Number of patients	Percentage		
None	71	88.7	63	78.7		
Erythema	7	8.7	8	10		
Stinging sensation	2	2.5	6	7.5		
Swelling	0	0	1	1.25		
Hyperpigmentation	0	0	2	2.5		

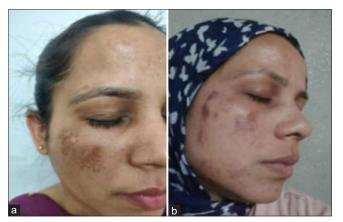

**Figure 4:** (a) Before and (b) after images of hyperpigmentation after glycolic acid (GA) peeling.

applying ice packs after the procedure to reduce inflammation may help to reduce the irritating side effects of both chemical peeling and laser.

In our study, delayed side effects during follow-up were not seen with GA peeling, but one patient developed hyperpigmentation after Nd: YAG laser treatment. None of the participants developed delayed mottled hypopigmentation. Fewer patients experienced side effects compared to other studies, probably due to a lesser number of sessions and a wider gap between subsequent sessions.

#### Limitation

Certain delayed side effects could have been missed due to the shorter duration of follow-up.

# CONCLUSION

Both chemical peeling and low-fluence Q-switched Nd: YAG laser provides significant improvement in melasma. However, laser treatment has the added advantage of requiring a comparatively lesser number of sessions compared to GA peeling while being equally or more efficacious. Lasers selectively target melanin in the skin, so a sufficient period to remove this pigment by melanophages may improve the efficacy of therapy, be economically beneficial, and improve patient compliance. Furthermore, serial photography of patients plays a crucial role since the significant reduction in MASI score is seen when compared to baseline and not when compared to previous sessions. The irritating effects of both therapies, though seen in a few patients, could be minimized by following proper pre and post-procedure care while minimizing delayed complications and requiring targeting the basic pathology of the disease while concurrently using maintenance treatment and photoprotection. Lasers, while promising effective results, come with a warning of causing delayed post-inflammatory hyperpigmentation.

Authors' contributions: Raina Arora: Principal investigator, literature search and review, data analysis, writing the manuscript, critical revision, approval of final version. Shreya Malhan: Designing the study, literature search and review, writing the manuscript, approval of the final version. Ravneet Kaur: Principal investigator, literature search and review, data analysis, writing the manuscript, critical revision, approval of final version. Dimple Chopra- Designing the study, literature search and review, data collection, critical revision, approval of the final version. Maninder Kaur: Literature search and review, data analysis, writing the manuscript, critical revision, approval of final version. Sharang Gupta: Designing the study, data collection and analysis, literature search and review, writing the manuscript, critical revision, approval of the final version.

**Ethical approval:** The research/study was approved by the Institutional Review Board at Baba Farid University of Health Sciences, Faridkot, number BFUHS/2K21p-TH/14771, dated 15<sup>th</sup> December, 2021.

**Declaration of patient consent:** The authors certify that they have obtained all appropriate patient consent.

Financial support and sponsorship: Nil.

**Conflicts of interest:** There are no conflicts of interest.

Use of artificial intelligence (AI)-assisted technology for manuscript preparation: The authors confirm that there was no use of artificial intelligence (AI)-assisted technology for assisting in the writing or editing of the manuscript and no images were manipulated using AI.

#### REFERENCES

1. Abdalla MA, Nayaf MS, Hussein SZ. Evaluation of vitamin D in melasma patients. Rev Rom Med Lab 2019;27:219-22.

- 2. Kheradmand M, Afshari M, Damiani G, Abediankenari S, Moosazadeh M. Melasma and thyroid disorders: A systematic review and metaanalysis. Int J Dermatol 2019;58:1231-8.
- 3. Handel AC, Miot LD, Miot HA. Melasma: A clinical and epidemiological review. An Bras Dermatol 2014;89:771-82.
- 4. Rodrigues M, Pandya AG. Melasma: Clinical diagnosis and management options. Australas J Dermatol 2015;56:151-63.
- Gupta AK, Gover MD, Nouri K, Taylor S. The treatment of melasma: A review of clinical trials. J Am Acad Dermatol 2006;55:1048-65.
- 6. Soleymani T, Lanoue J, Rahman Z. A practical approach to chemical peels: A review of fundamentals and step-by-step algorithmic protocol for treatment. J Clin Aesthet Dermatol 2018;11:21.
- Cassiano DP, Espósito AC, da Silva CN, Lima PB, Dias JA, Hassun K, *et al.* Update on melasma-part II: Treatment. Dermatol Ther (Heidelb) 2022;12:1989-2012.
- Arora P, Sarkar R, Garg VK, Arya L. Lasers for treatment of melasma and post-inflammatory hyperpigmentation. J Cutan Aesthet Surg 2012;5:93.
- 9. Aurangabadkar SJ. Optimizing Q-switched lasers for melasma and acquired dermal melanoses. Indian J Dermatol Venereol Leprol 2019;85:10-7.
- 10. Salam A, Dadzie OE, Galadari H. Chemical peeling in ethnic skin: An update. Br J Dermatol 2013;169:82-90.
- 11. Lim JT, Tham SN. Glycolic acid peels in the treatment of melasma among Asian women. Dermatol Surg 1997;23:177-9.
- 12. Bansal C, Naik H, Kar HK, Chauhan A. A comparison of lowfluence 1064-nm Q-switched Nd: YAG laser with topical 20% azelaic acid cream and their combination in melasma in Indian Patients. J Cutan Aesthet Surg 2012;5:266-72.
- 13. Kwon SH, Hwang YJ, Lee SK, Park KC. Heterogeneous pathology of melasma and its clinical implications. Int J Mol Sci 2016;17:824.

- 14. Sarkar R, Aurangabadkar S, Salim T, Das A, Shah S, Majid I, *et al.* Lasers in melasma: A review with consensus recommendations by Indian pigmentary expert group. Indian J Dermatol 2017;62:585-90.
- 15. Kaur J, Kaur T. A prospective, randomised, split-face comparative study of 50% glycolic acid peel versus laser toning in the treatment of melasma in Asian skin. Int J Res 2020;6:371.
- Kar HK, Gupta L, Chauhan A. A comparative study on efficacy of high and low fluence Q-switched Nd: YAG laser and glycolic acid peel in melasma. Indian J Dermatol Venereol Leprol 2012;78:165-71.
- 17. Javaheri SM, Handa S, Kaur I, Kumar B. Safety and efficacy of glycolic acid facial peel in Indian women with melasma. Int J Dermatol 2001;40:354-7.
- Kumari R, Thappa DM. Comparative study of trichloroacetic acid versus glycolic acid chemical peels in the treatment of melasma. Indian J Dermatol Venereol Leprol 2010;76:447.
- 19. Puri N. A study on fractional erbium glass laser therapy versus chemical peeling for the treatment of melasma in female patients. J Cutan Aesthet Surg 2013;6:148-51.
- 20. Sarkar R, Arsiwala S, Dubey N, Sonthalia S, Das A, Arya L, *et al.* Chemical peels in melasma: A review with consensus recommendations by Indian pigmentary expert group. Indian J Dermatol 2017;62:578-84.
- 21. Divya KG. Efficacy and safety of 70% glycolic acid versus Q Switched Nd: YAG laser in the treatment of melasma: A comparative study. Int J Res 2017;3:1.

How to cite this article: Arora R, Malhan S, Kaur R, Chopra D, Kaur M, Gupta S. Comparison of efficacy and safety of low-fluence neodymiumdoped yttrium aluminium garnet laser versus glycolic acid peeling in patients of melasma: A split-face study. J Cutan Aesthet Surg. doi: 10.25259/jcas\_43\_24