## Carbon Dioxide Laser Guidelines

The carbon dioxide  $(CO_2)$  laser is a versatile tool that has applications in ablative lasing and caters to the needs of routine dermatological practice as well as the aesthetic, cosmetic and rejuvenation segments. This article details the basics of the laser physics as applicable to the  $CO_2$  laser and offers guidelines for use in many of the above indications.

**KEYWORDS:** CO<sub>2</sub> laser, CO<sub>2</sub> pixel, dermatological surgery

#### INTRODUCTION

The carbon dioxide (CO<sub>2</sub>) laser is the gold standard in ablative lasers. Detailed knowledge of the machines is essential. Over the past decade, advances in laser technology have allowed dermatologists to improve the appearance of scars and wrinkles and to remove benign skin growths using both ablative and nonablative lasers. CO<sub>2</sub> laser treatment ensures minimal discomfort and rapid recovery, enabling a quick return to daily routine. The CO<sub>2</sub> laser emits an invisible infrared beam at 10,600 nm, targeting both intracellular and extracellular water. When light energy is absorbed by water-containing tissue, skin vaporization occurs.

#### INDICATIONS

#### Therapeutic

Actinic and seborrheic keratosis,<sup>[1-5]</sup> warts,<sup>[6-9]</sup> moles, skin tags, epidermal and dermal nevi,<sup>[10-15]</sup> xanthelasma.<sup>[16-19]</sup>

Other conditions that have been shown to respond favorably to CO<sub>2</sub> laser resurfacing include dermatofibroma,<sup>[20]</sup> rhinophyma,<sup>[21-25]</sup> severe cutaneous photodamage (observed in Favre-Racouchot syndrome), sebaceous hyperplasia, syringomas,<sup>[1,26-29]</sup> actinic cheilitis,<sup>[30-33]</sup> angiofibroma,<sup>[34-36]</sup> scar treatment,<sup>[37-39]</sup> keloid,<sup>[40-43]</sup> skin cancer,<sup>[44-47]</sup> neurofibroma,<sup>[48-50]</sup> diffuse actinic keratoses, granuloma pyogenicum,<sup>[51]</sup> and pearly penile papules.<sup>[52]</sup>

#### Aesthetic

Periorbital and perioral wrinkles,<sup>[53-55]</sup> facial resurfacing<sup>[56-60]</sup> and acne scars,<sup>[61-65]</sup> dyschromias including solar lentigines.<sup>[66,67]</sup>

#### CONTRAINDICATIONS

Isotretinoin use within the previous six months, active cutaneous bacterial or viral infection in the area to be treated, history of keloid formation or hypertrophic scarring, ongoing ultraviolet exposure, prior radiation therapy to treatment area, collagen vascular disease, chemical peel and dermabrasion.

#### **PREOPERATIVE PREPARATION**

#### **Informed consent**

Informed consent should be obtained before the procedure according to guidelines.<sup>[68]</sup> The consent form should specifically state the possible postoperative appearance of the treated area, possible pigmentation changes and need for post-treatment care.

#### Position

Position the patient according to the area of lesion such that the area to be treated is close to the laser [Table 1].

#### Aseptic measures

Gloves, mask and cap should be used by surgeons and assistants. Clean the area with povidone iodine 5% solution (spirit should not be used because it is inflammable).

Table 1: Appropriate positioning of the area to be treated

Area to be treated	Position
Face, chest and abdomen	Supine position
Sides of face, neck and body	Lateral position
Nape of neck and back	Prone position
Palms	Supine position with palms above his head
Soles	Prone position with extended ankle

#### Krupa Shankar DS, Chakravarthi M<sup>1</sup>, Rachana Shilpakar<sup>1</sup>

Professor and Head, 1 Resident, Department of Dermatology, Manipal Hospital, Bangalore, Karnataka, India

DOI: 10.4103/0974-2077.58519

#### Address for correspondence:

Dr. Chakravarthi M, Department of Dermatology, Manipal Hospital, 98 Rustom Bagh, HAL Airport Road, Bangalore - 560 017, Karnataka, India. E-mail: chakravarthi.mailer@gmail.com Depending upon the site and type of lesions, one of the following types of anesthesia can be given:

## Topical anesthesia

Eutectic Mixture of Local Anesthesia (EMLA) cream is used. Apply 2mg/cm<sup>2</sup> topically under occlusion for 60 min. The occlusion should be removed just before the procedure.

## Local infiltration

Lignocaine 2% with or without adrenaline 1:100000 is used. Dosage of lignocaine plain is 3 mg/kg and lignocaine with adrenaline is 7 mg/kg. Lignocaine with adrenaline should be avoided at areas with end arteries like fingers, toes, earlobes, nose, and penis. Local anesthesia (LA) is injected as follows:

- Using 30G needle with bevel pointing upward LA is injected immediately below the planned area of laser. Pinching the lesion before injection will reduce the pain.
- In case of palms and soles, insert the needle with 45° angulation to the skin surface.
- Inject the anesthesia while withdrawing and slowly to minimize the pain.
- Insert the needle at a distance from the lesion such that the tip of the needle is below the lesion after it is pushed in to its full length, failing which anesthesia will be deposited distal to the lesion
- Anesthesia must be infiltrated slowly and not pushed in briskly to avoid pain.

## Ring block

Ring block is employed to anesthetize fingers, toes and penis. The needle is inserted at the base of the fingers and toes on either side or a ring of anesthesia is deposited around the digit. The LA is injected while withdrawing. A distal digital nerve block on either sides of lateral nail folds can supplement a ring block for nail surgeries. In case of penile region, LA is given at the base of the shaft.

## Field block

LA is infiltrated circumferentially around the site blocking the nerve impulse from leaving the area. The actual surgical site is not injected. They are particularly useful when a large area needs to be anesthetized.

## **Eye protection**

Patient's eye should be protected with the eye shield or with wet gauze. Dermatologist and assistants should use wavelength-rated spectacles.

# GENERAL INSTRUCTIONS FOR THE OPERATION OF LASER

Krupa Shankar, et al.: Carbon dioxide laser guidelines

press the foot pedal to fire the laser. Vaporize the lesion in coiled, whorled, centrifugal, vertical or horizontal fashion. Vaporize the flat lesions from the top.

Pedunculated lesions can be excised by lasing from the base of the lesion. Hold the lesion with toothed forceps on the top, pull it to the side on the top of the wet gauze (to prevent charring of the normal skin). Always use wet gauze as dry gauze can catch fire.

Wipe the vaporized lesions with wet gauze. Always make sure to dry the area or wipe the water with dry gauze. Look for the raw areas. Coagulate the bleeding spots if any by defocusing the laser beam.

## LASER SPECIFICATIONS FOR VARIOUS DERMATOLOGICAL CONDITIONS AND SPECIAL CONCERNS

In additions to the above general measures that have to be adopted for lasing various cutaneous lesions, there are special considerations for some. The same and the laser settings are summarized in Table 2. Figures 1-14 show the results after  $CO_2$  laser in different conditions. It is important to know the relation between the power, irradiance and fluence before performing the procedure [Table 3].

## **POSTOPERATIVE CARE**

- Always apply hydrocolloid dressings on facial procedures, never undertake a facial procedure, if hydrocolloid dressings are unavailable. [See Appendix for instructions on use of hydrocolloid dressings].
- Apply topical antibiotics for the superficial lesions for one week.
- Allow the scabs to fall on own. Avoid picking.
- Emphasize on sunscreen application three times a day from day one for the lesions on the face and neck.
- Treat for post-inflammatory hyperpigmentation if any with Kligman's formula.
- Allow occlusive pressure dressing to remain in place for three to seven days.
- Look for healthy granulation tissue after removal of the occlusive dressing.
- Avoid contact with dust. Use handyplast if needed for a couple of days for protection.

## COMPLICATIONS

Minor complications although frequent, are usually of minimal consequence and include post-inflammatory hyperpigmentation, milia formation, perioral

Hold the hand piece perpendicular to the lesion and

## Table 2: Laser specifications and special considerations for various cutaneous lesions

Dermatological conditions	Laser settings	Comments
Actinic and seborrhoeic keratoses	4 to 7 watts super pulse mode	Topical local anesthesia applied under occlusion at lesions for 45 to 60 min prior to procedure.
Dermatosis papulosa nigra	3.5 to 4.5 watts super-pulsed repeat mode with 0.1 second on and 0.1 second off	Procedure carried out after applying topical LA at each lesion under occlusion.
Warts	9 to 15 watts continuous mode, continuous wave for common warts, use 4 to 6 watts superpulse for flat warts Filiform warts can be excised by	Precede the vaporization of all types of warts with superficial vaporization of a 1-mm margin of normal skin at half the fluence, before treating the actual lesion, to reduce lesional recurrence.
Palmoplantar warts	vaporizing the base 8 to 15 watts continuous mode, continuous wave	Precede the vaporization of all types of warts with superficial vaporization of a 1-mm margin of normal skin at half the fluence, before treating the actual lesion, to reduce lesional recurrence
Skin tags	4.5 to 7.5 watts continuous mode	Cut the base of the lesion in focused cutting mode, and avulse the skin tag, in case of giant skin tags, exsanguinate the lesion by applying hemostats to peduncle of anesthetized lesion for 5 min prior to laser avulsion
Epidermal and dermal nevi	4.5 to 7.5 watts super pulse mode	The procedure is repeated till the pigmented areas are visible. Do not go too deep to prevent scar formation
Intradermal and melanocytic nevi on face	4.5 to 7.5 watts super pulse mode	Always send the excised specimen for histopathology and keep a close watch for recurrence for lesions with reported junctional activity. Review the patient on Days 30, 120, 360. If any pigment is noted at treated area, vaporize and repeat follow-up as above
Syringomas, angiofibroma, sebaceous hyperplasia, senile comedones	4.5 to 6.5 watts super pulse mode	In case of syringomas, mark all the lesions with skin marking pen, as they will be rendered invisible after infiltration of anesthetic. The marks must be made with a thin-tipped surgical pen and must circumambulate each lesion
Scars Granuloma pyogenicum	<ul><li>2.5 to 4.5 watts super pulse mode</li><li>9 to 15 watts continuous mode,</li><li>continuous wave</li></ul>	Coagulate the lesion including the cuff with slight defocusing to avoid puncturing the lesions which will lead to torrential bleeding To attain hemostasis during the procedure, pinch the lesion between the thumb and index finger of the left, hand or apply tourniquet at proximal end
Earlobe keloids	9 to 15 watts continuous mode, continuous wave for large earlobe lesions and 4 to 7 watts super pulse for smaller lesions	Follow up the patient at Day 3, 7, 14 and 30, and inject intralesional triamcinalone at site of healed keloids showing early signs of recurrence
Mucocele Pearly penile papules	3.5 to 4.5 watts super pulse mode 3.5 to 4.5 watts super pulse mode using single fixed pulses of 0.1 to 0.5 sec	Mark the outer border of the lesion with dotted lines
Nail bed reconstruction	8 to 12 watts continuous mode	Mark the part of the nail to be avulsed with marker pen. Vaporize the nail in vertical fashion running from the proximal to distal end over the marked line. Separate the nail fold from the nail bed with nail elevator, separate proximal and lateral nail folds from nail plate with curved nail elevator. Avulse the part of the nail from the laser marked line to the lateral nail fold. Vaporize the overhanging mass of lateral nail fold tissue that contributes to onychocryptosis
Nail bed biopsy	6.5 to 8.5 watts super pulse mode	Mark a round of 4 to 5 mm on the nail plate just above the site of biopsy Perform the punch biopsy from the nail bed, the size being 1 mm lesser than the avulsed nail plate Put back the circular piece of nail bed on the top of the biopsy area to seal the wound

dermatitis, acne and/or rosacea exacerbation and contact dermatitis. Hyperpigmentation or erythema over the treated area is common in colored skin and causes anxiety to patients. However, this is temporary, lasting for only about six weeks and gradually improves.

More serious complications include localized viral, bacterial, and candidial infection, delayed hypopigmentation,

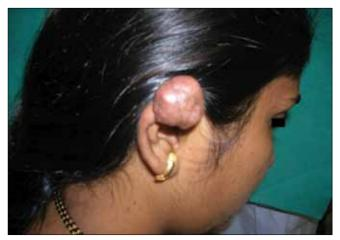

Figure 1: Earlobe keloid before laser

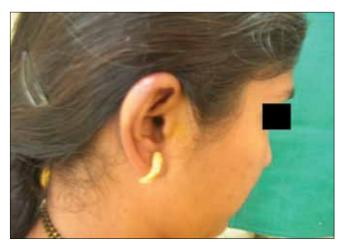

Figure 2: Earlobe keloid after laser

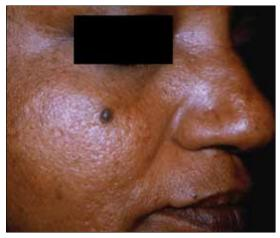

Figure 3: Melanocytic nevi before laser

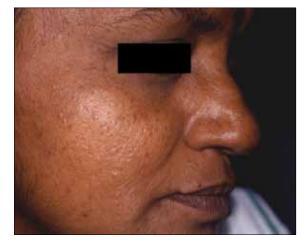

Figure 4: Melanocytic nevi has healed without scarring after laser

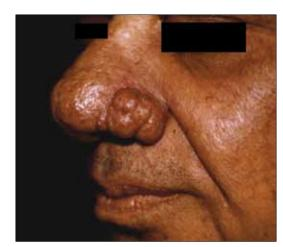

Figure 5: Pre-treatment photograph of rhinophyma

persistent erythema, and prolonged healing. The most severe complications are hypertrophic scarring,

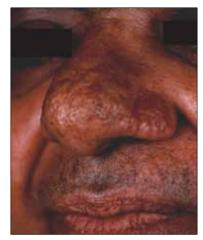

Figure 6: Laser ablation of rhinophyma has healed well with mild residual surface irregularity

disseminated infection, and ectropion. Early detection of complications and rapid institution of appropriate therapy

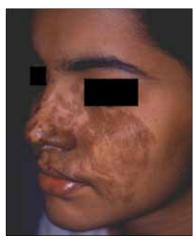

Figure 7: Beckers melanosis on face before treatment

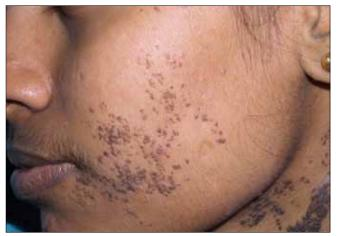

Figure 9: Verrucous epidermal nevus involving left cheek and neck

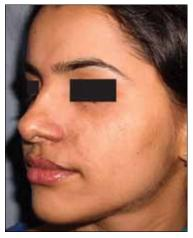

Figure 8: Significant reduction in pigmentation due to Beckers melanosis after laser

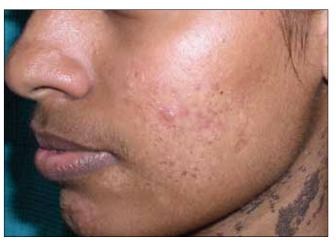

Figure 10: Verrucous epidermal nevus on cheek cleared with mild post-inflammatory hypopigmentation and scarring

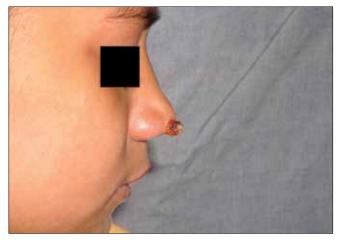

Figure 11: Granuloma telangiectaticum, pre-treatment

are extremely important. Delay in treatment can have severe deleterious consequences including permanent scarring and dyspigmentation.

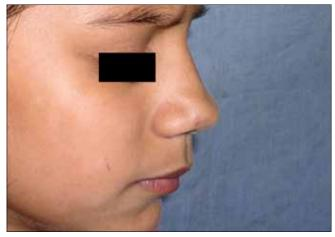

Figure 12: Effective ablation of granuloma telangiectaticum by laser

## PRACTICAL TIPS ON USE OF $OO_2$ LASER

• Always use hand piece pointer on skin to cut.

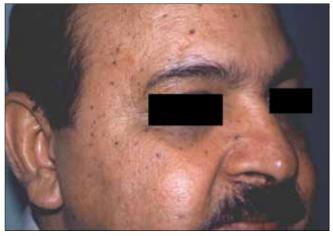

Figure 13: Multiple, brown-black papules of Dermatosis papulosa nigra on face

Table 3: The relation between irradiance and fluence

Power	Irradiance [w/cm <sup>2</sup> ]	Fluence
0.5	6369.43	5.14
1.0	12738.85	11.46
2.0	25477.7	22.93
3.0	38216.56	34.39
4.2	53503.18	48.15
6	76433.12	68.79
6.3	80254.78	72.23
9	114547.54	103.09

- Remember, lens focuses beam and renders it collimated.
- Moving hand piece away [defocusing] leads to logarithmic fall in irradiance; use this to coagulate.
- Super-pulse CO<sub>2</sub> laser reduces dwell time, maximizes power.
- Use continuous wave in highly vascular lesions and areas, debulking and where esthetics is not an issue *e.g.*, foot.
- Under-treat, eschew therapeutic greed.
- Laser settings in texts are often for collimated hand pieces, read carefully before applying. One-third to one-fourth the irradiance suggested in the texts seems to deliver the results.
- The newer CO<sub>2</sub> lasers with advanced output control software when used in the super-pulsed mode for carrying out free hand procedures are versatile devices with numerous therapeutic options.

## **GUIDELINES FOR CO<sub>2</sub> PIXEL LASER**

- Apply topical anesthesia liberally. Occlude the anesthetic cream with provided plastic sheets and 3M transpore and leave it for 30-45 min.
- After 30-45 min, remove the occlusion and wipe the anesthesia completely with dry gauze.

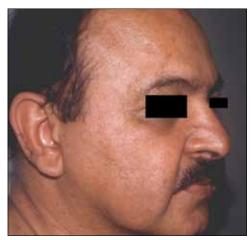

Figure 14: Dermatosis papulosa nigra effectively cleared with laser

### Appendix

How to use hydrocolloid dressings?	
Remove the dressing before bath	
Wipe the pus-like material with wet cotton	
Wash the area with soap and water when you take bath	
Press the area dry after bath	
Paint the area and skin around it with povidone iodine 5% solution Wait for 3 min for the solution to dry	
Apply the dressing, so that the sticky side of the dressing which adher to the paper sticks to the wound	es
Please remember that when you change the dressing you will find a yellowish brown material which may look and smell like pus, but this is not pus, it is the material in the dressing which melts when it comes into contact with the wound	
Calibration of CO <sub>2</sub> laser fluence <sup>[69]</sup>	
Power = joules/sec watts	
Spot size = $\pi R^2$	
R = Radius = Diameter/2 cm	
Irradiance = Power/spot size	
$Fluence = Irradiance \times Time  in sec$	
If	
Diameter = 0.1 mm = 0.01 cm	
Time = $0.9 \text{ m sec} = 0.0009 \text{ sec}$	
Radius = 0.005 cm	
Radius <sup>2</sup> = 0.000025 cm	
Spot size = $\pi R^2 = 0.00007857$	
Calibration of CO <sub>2</sub> pixel laser	
W = J/sec	
21 W = 21J/1 sec $\Rightarrow$ 21W $\times$ 1 sec = 21J	
$\Rightarrow$ 21 W $\times$ 0.5 sec = 10.5J	
We are using the 7*7 tip, hence 49 pixel dots.	
For each pixel dot: 10.5 W/49 pixels = 0.21 W/pixel dot	
The diameter of each pixel dot is 100 micron:	
$J = W/A \Rightarrow 0.21/(0.1)2*II/4 = 26.75 J/P/cm^2$	

- Set the pixel laser at 21 watts.
- Give single pass using 7\*7 tip, that is, 49 pixel dots. Avoid overlapping but give two passes if scars are deep.
- Apply hydrocolloid dressing for 12 h.
- Procedure has to be repeated every month for four months.

#### REFERENCES

- 1. Trimas SJ, Ellis DA, Metz RD. The carbon dioxide laser: An alternative for the treatment of actinically damaged skin. Dermatol Surg 1997;23:885-9.
- 2. Phahonthep R, Sindhuphak W, Sriprajittichai P. Lidocaine iontophoresis versus EMLA cream for  $CO_2$  laser treatment in seborrheic keratosis. J Med Assoc Thai 2004;87:S15-8.
- Fulton JE, Rahimi AD, Helton P, Dahlberg K, Kelly AG. Disappointing results following resurfacing of facial skin with CO<sub>2</sub> lasers for prophylaxis of keratosis and cancers. Dermatol Surg 1999;25:729-32.
- Fitzpatrick RE, Goldman MP, Ruiz-Esparza J. Clinical advantage of the CO<sub>2</sub> laser superpulsed mode. Treatment of verruca vulgaris, seborrheic keratosis, lentigines and actinic cheilitis. J Dermatol Surg Oncol 1994;20:449-56.
- 5. Quaedvlieg PJ, Ostertag JU, Krekels GA, Neumann HA. Delayed wound healing after three different treatments for widespread actinic keratosis on the atrophic bald scalp. Dermatol Surg 2003;29:1052-6.
- Lauchli S, Kempf W, Dragieva G, Burg G, Hafner J. CO<sub>2</sub> laser treatment of warts in immunosuppressed patients. Dermatology 2003;206:148-52.
- 7. Geronemus RG, Kauvar AN, McDaniel DH. Treatment of recalcitrant verrucae with both the ultrapulse  $CO_2$  and PLDL pulsed dye lasers. Plast Reconstr Surg 1998;101:2010.
- 8. Landsman MJ, Mancuso JE, Abramow SP. Carbon dioxide laser treatment of pedal verrucae. Clin Podiatr Med Surg 1992;9:659-69.
- 9. Lim JT, Goh CL. Carbon dioxide laser treatment of periungual and subungual viral warts. Australas J Dermatol 1992;33:87-91.
- Hohenleutner U, Wlotzke U, Konz B, Landthaler M. Carbon dioxide laser therapy of a widespread epidermal nevus. Lasers Surg Med 1995;16:288-91.
- 11. Khoo L. Carbon dioxide laser treatment of benign skin lesions. National Skin Centre Experience 2001;12:2.
- 12. Verma KK, Ovung EM. Epidermal and sebaceous nevi treatment with CO, laser. Indian J Dermatol Venereol Leprol 2002;68:23-4.
- Ratz JL, Bailin PL, Wheeland RG. Carbon dioxide laser treatment of epidermal nevi. J Dermatol Surg Oncol 1986;12:567-70.
- 14. Boyce S, Alster TS. CO<sub>2</sub> laser treatment of epidermal nevi: Long-term success. Dermatol Surg 2002;28:611-4.
- 15. Hohenleutner U, Landthaler M. Laser therapy of verrucous epidermal naevi. Clin Exp Dermatol 1993;18:124-7.
- 16. Raulin C, Schoenermark MP, Werner S, Greve B. Xanthelasma palpebrarum: Treatment with the ultrapulsed CO<sub>2</sub> laser. Lasers Surg Med 1992;24:122-7.
- 17. Alster TS, West TB. Ultrapulse CO<sub>2</sub> laser ablation of xanthelasma. J Am Acad Dermatol 1996;34:848-9.
- Ullmann Y, Harshai Y, Peled IJ. The use of CO<sub>2</sub> laser for the treatment of xanthelasma palpebrarum. Ann Plast Surg 1993;31:504-7.
- Gladstone GJ, Beckman H, Elson LM. CO<sub>2</sub> laser excision of xanthelasma lesion. Arch Ophthalmol 1985;103:440-2.
- Krupa Shankar DS, Kushalappa AA, Suma KS, Pai SA. Multiple dermatofibromas on face treated with carbon dioxide laser. Indian J Dermatol Venereol Leprol 2007;73:194-5.
- 21. Simo R, Sharma VL. The use of the  $CO_2$  laser in rhinophyma surgery: Personal technique and experience, complications and long-term results. Fac Plast Surg 1998;14:287-95.
- 22. Goon PK, Dalal M, Peart FC. The gold standard for decortication of

rhinophyma: Combined erbium-YAG/CO $_{\rm 2}$  laser. Aesthetic Plast Surg 2004;28:456-60.

- 23. Bohigian RK, Sharpshay SM, Hybels RL. Management of rhinophyma with carbon dioxide laser: Lahey Clinic experience. Lasers Surg Med 1988;8:397-401.
- Sharpshay SM, Strong MS, Anatasi GW, Vaughan CW. Removal of Rhinophyma with the CO<sub>2</sub> laser: A preliminary report. Arch Otolaryngol 1980;106:257-9.
- 25. Greenbauns SS, Krull EA, Watrick K. Comparison of  $CO_2$  laser and electrosurgery in the treatment of rhinophyma. J Am Acad Dermatol 1988;18:363-8.
- 26. Wang JI, Roenigk HH Jr. Treatment of multiple facial syringomas with the carbon dioxide laser. Dermatol Surg 1999;25:136-9.
- 27. Wheeland RG, Bailin PL, Reynolds OD, Ratz JL. Carbon dioxide laser vaporization of multiple facial syringomas. J Dermatol Surg Oncol 1986;12:225-8.
- 28. Nerad JA, Anderson RL.  $CO_2$  laser treatment of eyelid syringomas. Ophthal Plast Reconstr Surg 1988;4:91-4.
- 29. Kang WH, Kim NS, Kim YB, Shim WC. A new treatment for syringoma: Combination of carbon dioxide laser and trichloroacetic acid. Dermatol Surg 1998;24:1370-4.
- 30. Duane C, Whitaker MD. Microscopically proven cure of actinic cheilitis by CO, laser. Lasers Surg Med 2005;7:520-3.
- 31. Laws RA, Wilde JL, Grabski WJ. Comparison of electrodessication with  $CO_2$  laser for the treatment of actinic cheilitis. Dermatol Surg 2000;26:349-53.
- Alamillos-Granados FJ, Naval-Gias L, Dean-Ferrer A, Alonso del Hoyo JR. Carbon dioxide laser vermilionectomy for actinic cheilitis. J Oral Maxillofac Surg 1993;51:118-21.
- Zelickson BD, Roenigk RK. Actinic cheilitis: Treatment with the carbon dioxide laser. Cancer 1990;65:1307-11.
- Belmar P, Boixeda P, Baniandres O, Fernandez-Lorente M, Arrazola JM. Long-term follow up of angiofibromas treated with CO<sub>2</sub> laser in 23 patients with tuberous sclerosis. Actas Dermosifiliogr 2005;96:498-503.
- 35. Papadavid E, Markey A Bellaney G, Walker NP. Carbon dioxide and pulsed dye laser treatment of angiofibromas in 29 patients with tuberous sclerosis. Br J Dermatol 2002;147:337-42.
- Verma KK, Ovung EM, Sirka CS. Extensive facial angiofibromas in tuberous sclerosis treated with carbon dioxide laser abrasion. Dermato Surg 2001;67:326-8.
- 37. Lupton JR, Alster TS. Laser scar revision. Dermatol Clin 2002;20:55-65.
- 38. Ostertag JU, Theunissen CC, Neumann HA. Hypertrophic scars after therapy with  $CO_2$  laser for treatment of multiple cutaneous neurofibromas. Dermatol Surg 2002;28:296-8.
- 39. Kand DH, Park SH, Koo SH. Laser resurfacing of smallpox scars. Plast Reconst Surg 2005;116:259-65.
- Nowak KC, McCormack M, Koch RJ. The effect of superpulsed carbon dioxide laser energy on keloid and normal dermal fibroblast secretion of growth factors: A serum-free study. Plast Reconstr Surg 2000;105:2039-48.
- Apfelberg DB, Maser MR, Lash H, White D, Weston J. Preliminary results of argon and carbon dioxide laser treatment of keloid scars. Lasers Surg Med 1984;4:283-90.
- Cheng ET, Pollard JD, Koch RJ. Effect of blended CO<sub>2</sub> and erbium: YAG laser irradiation on normal and keloid fibroblasts: A serum-free study. J Clin Laser Med Surg 2003;21:337-43.
- 43. Krupa Shankar DS, Gupta V. Management of ear rim keloid with carbon dioxide laser. Indian J Dermatol Venereol Leprol 2007;73:445.
- 44. Kim ES, Kim KJ, Chang SE, Lee MW, Choi JH, Moon KC, *et al*. Metaplastic ossification in a cutaneous pyogenic granuloma: A case report. J Dermatol 2004;31:326-9.
- Vaosse V, Clerici T, Fusade T. Bowen disease treated with scanned pulsed high energy CO<sub>2</sub> laser. Follow-up of 6 cases. Ann Dermatol Venereol 2001;128:1220-4.
- 46. Nouri K, Chang A, Trent JT, Jiminez GP. Ultrapulse CO<sub>2</sub> used for the

successful treatment of basal cell carcinomas found in patients with basal cell nevus syndrome. Dermatol Surg 2002;28:287-90.

- 47. Humphreys TR, Malhotra R, Scharf MJ, Marcus SM, Starkus L, Calegari K. Treatment of superficial basal cell carcinoma and squamous cell carcinoma *in situ* with a high-energy pulsed carbon dioxide laser. Arch Dermatol 1998;134:1247-52.
- Lapid-Gortzak R, Lapid O, Monos T, Lifshitz T. CO<sub>2</sub> -laser in the removal of a plexiform neurofibroma from the eyelid. Ophthalmic Surg Lasers 2000;31:432-4.
- 49. Becker DW. Use of the carbon dioxide laser in treating multiple cutaneous neurofibromas. Ann Plast Surg 1991;26:582-6.
- Roenigk RK, Ratz JL. CO<sub>2</sub> laser treatment of cutaneous neurofibromas. Dermatol Surg Oncol 1987;13:187-90.
- 51. Raulin C, Petzoldt D, Werner S. Granuloma pyogenicum—Removal with the CO, laser. Hautarzt 1997;48:402-5.
- 52. Magid M, Garden JM. Pearly penile papules: Treatment with the carbon dioxide laser. J Dermatol Surg Oncol 1989;15:552-4.
- Fitzpatrick RE, Goldman MP, Satur NM, Tope WD. Pulsed carbon dioxide laser resurfacing of photo-aged facial skin. Arch Dermatol 1996;132:395-402.
- 54. Pitanguy I, Soares GL, Machado BH, de Amorim NF. CO<sub>2</sub> laser peeling associated with the 'round lifting' technique. J Cosmet Laser Ther 1999;1:145-52.
- 55. Papadavid, Evangelia MD, Katsambas, Andreas MD. Lasers for facial rejuvenation: A review. Int J Dermatol 2003;42:480-7.
- Alster T, Hirsch R. Single-pass CO<sub>2</sub> laser skin resurfacing of light and dark skin: Extended experience with 52 patients. J Cosmet Laser Ther 2003;5:39-42.
- 57. Tanzi EL, Alster TS. Single-pass carbon dioxide versus multiple-pass Er:YAG laser skin resurfacing: A comparison of postoperative wound healing and side-effect rates. Dermatol Surg 2003;29:80-4.
- 58. Huilgol SC, Poon E, Calonje E, Seed PT, Huilgol RR, Markey AC, *et al.* Scanned continuous wave CO, Laser resurfacing: A closer look at the

different scanning modes. Dermatol Surg 2001;27:467-70.

- 59. Lent WM, David LM. laser resurfacing: A safe and predictable method of skin resurfacing. J Cutan Laser Ther 1999;1:87-94.
- 60. Goodman GJ. Carbondioxide Laser resurfacing: Preliminary observations on short-term follow up. A subjective study of 100 patients attitudes and outcomes. Dermatol Surg 1998;24:665-72.
- 61. Weinstein C. Carbon dioxide Laser resurfacing: Long-term follow-up in 2123 patients. Clin Plast Surg 1998;25:109-30.
- 62. Sawcer D, Lee HR, Lowe NJ. Lasers and adjunctive treatments for facial scars. J Cutan Laser Ther 1999;1:77-85.
- Goh CL, Khoo L. Laser skin resurfacing treatment outcome of facial scars and wrinkles in Asians with skin type III-IV with the Unipulse CO<sub>2</sub> laser system. Singapore Med J 2002;43:28-32.
- 64. Tanzi EL, Alster TS. Single-pass carbon dioxide versus multiple-pass Er:YAG Laser skin resurfacing: A comparison of postoperative wound healing and side-effect rates. Dermatol Surg 2003;29:80-4.
- Goodman GJ. Carbon dioxide laser resurfacing: Preliminary observations on short-term follow up: A subjective study of 100 patients' attitudes and outcomes. Dermatol Surg 1998;24:665-72.
- Stern RS, Dover JS, Levin JA, Arndt KA. Laser therpy versus cryo therapy of lentigines: A comparative trial. J Am Acad Dermatol 1994;30:985-7.
- 67. Dover JS, Smoller BR, Stern RS, Rosen S, Arndt KA. Low-fluence carbon dioxide laser irradiation of lentigines. Arch Dermatol 1986;124:8.
- Krupashankar DS. Standard guidelines of care: CO<sub>2</sub> laser for removal of benign skin lesions and resurfacing. Indian J Dermatol Venereol Leprol 2008;74:61-7.
- Rosio TJ. Basic laser physics. In: Roenigk RK, Ratz JL, Roenigk HH. Roenigk's dermatologic surgery. 3<sup>rd</sup> ed. New York: Informa Healthcare; 2007. p. 607-24.

Source of Support: Nil, Conflict of Interest: None declared.

## **Multiple-Choice Questions**

- 1. Which of the following is true about CO<sub>2</sub> laser?
  - (a) It is an ablative laser
  - (b) It is a non-ablative laser
  - (c) It is a semi-ablative laser
  - (d) It is a minimally ablative laser
  - The wavelength of the  $CO_2$  laser is
  - (a) 10,600 nm
    - (b) 1,064 nm
    - (c) 2,640 mm
    - (d) 10,640 nm
- 3. The chromophore for  $CO_2$  laser is
  - (a) Air

2.

- (b) Water
- (c) Melanin
- (d) Hemoglobin
- 4. The following is not an absolute contraindication for  $CO_2$  laser therapy:
  - (a) Patient on isotretinoin
  - (b) Keloidal tendency
  - (c) Active viral infection
  - (d) Skin phototype 4 and 5
- 5. The following must not be used to sterilize the treatment area in  $CO_2$  laser therapy:
  - (a) Povidone iodine
  - (b) Chlorhexidine
  - (c) Cetrimide
  - (d) Ethanol
- 6. This equipment is mandatory while carrying out a CO<sub>2</sub> laser procedure
  - (a) Cold air blower
  - (b) Airconditioning
  - (c) Smoke evacuator
  - (d) Operating theatre lights
- 7. Dermatosis papulosa nigra is treated with the following type of anesthesia:
  - (a) Ring block
  - (b) Field block
  - (c) Topical anesthesia
  - (d) General anesthesia
  - To cut with the CO<sub>2</sub> laser, which mode is most suited?
  - (a) Focused

8.

- (b) Defocused
- (c) Fractionated
- (d) Collimated

Answers 1. a, 2. a, 3. b, 4. d, 5. d, 6. c, 7. c, 8. a.